



## Digital Receipt

This receipt acknowledges that Turnitin received your paper. Below you will find the receipt information regarding your submission.

The first page of your submissions is displayed below.

Submission author: Dewa Ayu Putu Sri Masyeni  
Assignment title: Article  
Submission title: Chloroquine-induced Prolonged QT Interval in COVID-19 Pati...  
File name: BPJ\_Vol\_14\_No\_1\_1-5.pdf  
File size: 442.85K  
Page count: 5  
Word count: 2,553  
Character count: 13,873  
Submission date: 14-Dec-2021 06:48PM (UTC+0700)  
Submission ID: 1730140922



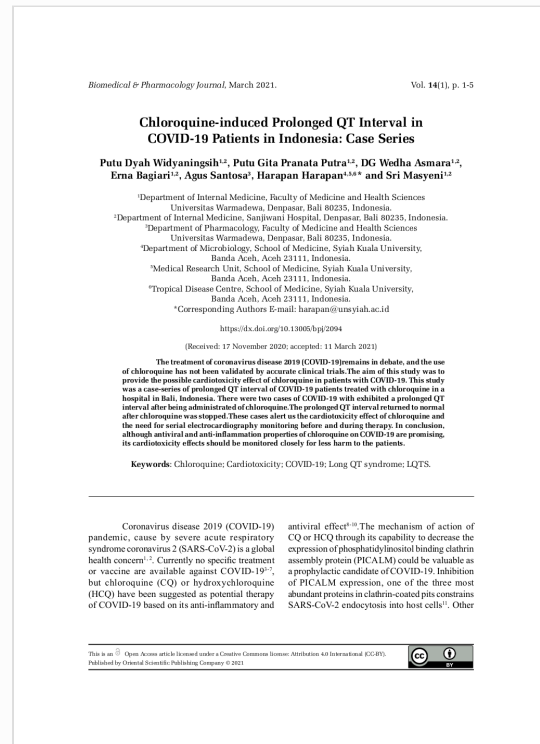

# Chloroquine-induced Prolonged QT Interval in COVID-19 Patients in Indonesia: Case Series

*by* Dewa Ayu Putu Sri Masyeni

---

**Submission date:** 14-Dec-2021 06:48PM (UTC+0700)

**Submission ID:** 1730140922

**File name:** BPJ\_Vol\_14\_No\_1\_1-5.pdf (442.85K)

**Word count:** 2553

**Character count:** 13873

## Chloroquine-induced Prolonged QT Interval in COVID-19 Patients in Indonesia: Case Series

Putu Dyah Widyaningsih<sup>1,2</sup>, Putu Gita Pranata Putra<sup>1,2</sup>, DG Wedha Asmara<sup>1,2</sup>,  
Erna Bagiari<sup>1,2</sup>, Agus Santosa<sup>3</sup>, Harapan Harapan<sup>4,5,6\*</sup> and Sri Masyeni<sup>1,2</sup>

<sup>1</sup>Department of Internal Medicine, Faculty of Medicine and Health Sciences  
Universitas Warmadewa, Denpasar, Bali 80235, Indonesia.

<sup>2</sup>Department of Internal Medicine, Sanjiwani Hospital, Denpasar, Bali 80235, Indonesia.

<sup>3</sup>Department of Pharmacology, Faculty of Medicine and Health Sciences  
Universitas Warmadewa, Denpasar, Bali 80235, Indonesia.

<sup>4</sup>Department of Microbiology, School of Medicine, Syiah Kuala University,  
Banda Aceh, Aceh 23111, Indonesia.

<sup>5</sup>Medical Research Unit, School of Medicine, Syiah Kuala University,  
Banda Aceh, Aceh 23111, Indonesia.

<sup>6</sup>Tropical Disease Centre, School of Medicine, Syiah Kuala University,  
Banda Aceh, Aceh 23111, Indonesia.

\*Corresponding Authors E-mail: harapan@unsyiah.ac.id

<https://dx.doi.org/10.13005/bpj/2094>

(Received: 17 November 2020; accepted: 11 March 2021)

The treatment of coronavirus disease 2019 (COVID-19) remains in debate, and the use of chloroquine has not been validated by accurate clinical trials. The aim of this study was to provide the possible cardiotoxicity effect of chloroquine in patients with COVID-19. This study was a case-series of prolonged QT interval of COVID-19 patients treated with chloroquine in a hospital in Bali, Indonesia. There were two cases of COVID-19 with exhibited a prolonged QT interval after being administered of chloroquine. The prolonged QT interval returned to normal after chloroquine was stopped. These cases alert us the cardiotoxicity effect of chloroquine and the need for serial electrocardiography monitoring before and during therapy. In conclusion, although antiviral and anti-inflammation properties of chloroquine on COVID-19 are promising, its cardiotoxicity effects should be monitored closely for less harm to the patients.

**Keywords:** Chloroquine; Cardiotoxicity; COVID-19; Long QT syndrome; LQTS.

Coronavirus disease 2019 (COVID-19) pandemic, cause by severe acute respiratory syndrome coronavirus 2 (SARS-CoV-2) is a global health concern<sup>1,2</sup>. Currently no specific treatment or vaccine are available against COVID-19<sup>3-7</sup>, but chloroquine (CQ) or hydroxychloroquine (HCQ) have been suggested as potential therapy of COVID-19 based on its anti-inflammatory and

antiviral effect<sup>8-10</sup>. The mechanism of action of CQ or HCQ through its capability to decrease the expression of phosphatidylinositol binding clathrin assembly protein (PICALM) could be valuable as a prophylactic candidate of COVID-19. Inhibition of PICALM expression, one of the three most abundant proteins in clathrin-coated pits constrains SARS-CoV-2 endocytosis into host cells<sup>11</sup>. Other

mechanisms by which CQ against SARS-CoV-2 are acidic environment inside lysosomes and late endosomes alteration, exosome release and phagolysosomal fusion, and host cytokine storm inhibition<sup>12</sup>. The limitation of CQ has been widely published due to cardiotoxicity<sup>13</sup>, hepatotoxicity<sup>14</sup>, and hematotoxicity<sup>15</sup>. The common cardiac toxicities due to CQ are not well demarcated. The most common side effect of CQ on the cardiac disturbance is prolonged QT interval (LQT), atrioventricular block (AV) block, and a prolonged QRS complex. LQT is the result of atypical repolarization of the ventricular myocardium resulting in lengthening of the QT interval on the electrocardiogram. In females, the normal corrected QT interval is 430-440 milliseconds (ms), with males slightly lower at 410-420 ms and LQT when it is more than 500 ms<sup>16</sup>.

There is no report of cardiac ischemia as the side effect of CQ against COVID-19. Long term use of CQ has reported causing coronary arterial disease among SLE patients<sup>17</sup> but not in short term use. We describe two cases of COVID-19 at Sanjiwani Hospital of Bali, presented unusual manifestation of CQ side effect on the cardiac rhythm, a case with ischemia at the anteroseptal lead of electrocardiography (ECG) while another case with usual CQ side LQT. This report warns the physician about the unusual manifestation of CQ adverse effect and the importance of ECG monitoring during CQ treatment.

### Cases Report

#### Case 1

A 40-years-old woman presented with a chief complaint of cough and chest discomfort 12 days after contact with her husband, a positive COVID-19 patient. She experienced mild headaches and fever two days prior admission to the hospital. She had a history of bronchitis and hemorrhoid and worked as a seller at the local art market. She did not have any past medical history such as diabetes, hypertension, nor other comorbidities. Physical examination showed vital signs within normal limits, blood pressure of 120/70 mmHg, heart rate 92x/minute, respiratory rate 22x/minute, temperature axilla of 37.3°C, and oxygen saturation of 98% in room air. All other examination revealed to be normal.

Laboratory examination showed white blood cell  $7.21 \times 10^3/\mu\text{L}$ , neutrophil 52.5% and

lymphocyte 41.2%, hemoglobin 9.6 g/dL with hematocrit 30.2% (MCV 68.3 and MCH 21.7), thrombocyte  $338 \times 10^9/\text{L}$ , random blood glucose of 89 mg/dL, ureum 19.8 mg/dL, creatinine serum 0.55 mg/dL, sodium 141 mmol/L, potassium 3.3 mmol/L and chloride 107 mmol/L. Chest radiograph showed an increase in broncho-vascular marking in both lung fields. ECG showed normal sinus rhythm with a corrected QT interval (QTc) interval of 459 ms (Fig. 1A). The patient was diagnosed with positive COVID-19 by real-time polymerase chain reaction (RT-PCR) with mild hypochromic microcytic anemia due to iron deficiency. The patient then was treated with 500 mg of azithromycin once daily, 500 mg of chloroquine sulfate twice daily, and 75 mg of oseltamivir twice daily along with a high dose of vitamin C.

On daily evaluation she appeared to be normal, her vital sign and physical examination within normal limit, cough disappear after 3 days of therapy. She kept complaining of headaches and sleeping difficulty during the night. A counseling session with psychiatric was scheduled and she was diagnosed with mild anxiety. A daily dose of 0.5 mg alprazolam was given with partial effect. On day 4<sup>th</sup> of therapy, she complained a frequent episode of nausea and vomiting followed by chest discomfort. An ECG was performed, and showed normal sinus rhythm with an increased QTc interval to 510 ms (Fig. 1B). The therapy of azithromycin, oseltamivir, and chloroquine was then halted, and patient was put under close examination to an episode of cardiac abnormality. After four days of only supportive therapy, her QTc was returned to normal (Fig. 1C). Her RT-PCR showed negative results two days later and she was then declared negative for COVID-19 after 10 days of hospital treatment and suggested to continue self-isolation at home.

#### Case 2

A 51-years-old male presented to the emergency department with a sore throat after one-week of contact with a confirmed COVID-19 patient. He did not have other signs of COVID-19 such as fever, cough, runny nose nor shortness of breath. He denied any comorbidities such as diabetes, hypertension, nor other chronic illnesses. Physical examination revealed normal vital signs, normal heart, and lung sounds. Baseline ECG



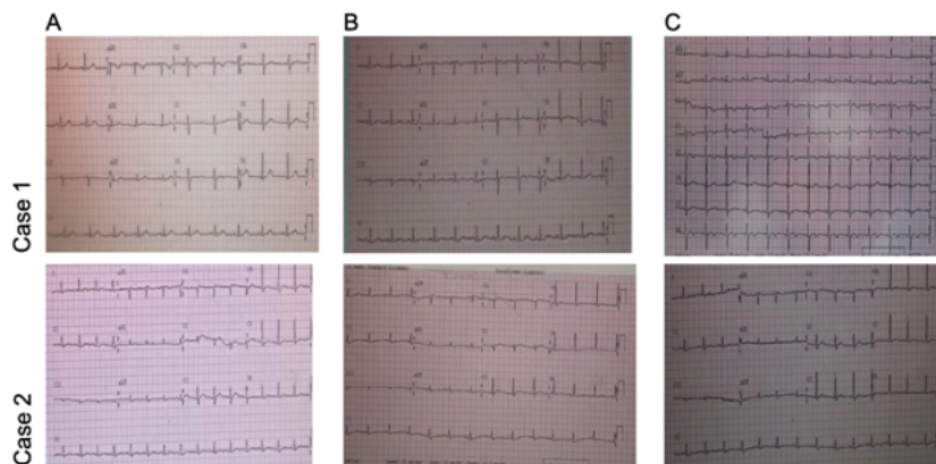

**Fig. 1.** Serial chest electrocardiography before chloroquine treatment (A), prolonged QT interval during chloroquine treatment (B) and after chloroquine discontinuation (C) of the first and second COVID-19 patient

was normal sinus rhythm (**Fig.1D**), white blood cell  $15.55 \times 10^3/\mu\text{L}$ ; absolute neutrophil count  $7.16 \times 10^3/\mu\text{L}$  and lymphocyte  $6.02 \times 10^3/\mu\text{L}$ ; hemoglobin 14.9 g/dL with hematocrit 41.6% (MCV 85.8 and MCH 30.9). Thrombocyte  $283 \times 10^3/\mu\text{L}$ , random blood glucose of 112 mg/dL, ureum 24.6 mg/dL, creatinine serum 0.77 mg/dL, sodium 142 mmol/L, <sup>17</sup>assium 3.4 mmol/L, chloride 104 mmol/L, aspartate transaminase 24 U/L, and alanine transaminase 34 U/L. Chest radiograph, the revealed bronchovascular patterns in both lungs. He was put on 500 mg of azithromycin once daily, 500 mg of chloroquine sulfate twice daily, and 75 mg of oseltamivir twice daily along with a high dose of vitamin C on admission. On the day 3<sup>rd</sup> of CQ treatment, there was an increase of QTc interval, become 530 ms (**Fig.1E**) and CQ was discontinued. On follow-up ECG, QTc interval returned to normal with normal sinus rhythm. He was discharged on the day 11<sup>th</sup> of his admission when the second RT-PCR was negative of SARS-CoV-2.

## DISCUSSION

Apart to treat malaria<sup>20</sup> CQ is frequently used in the management of rheumatoid arthritis, systemic lupus erythematosus, and other connective tissue disorders<sup>17-19</sup>. Recently, without strong evidence of efficacy, CQ has been proposed as an

effective treatment option of COVID-19. Cardiac toxicities induced CQ is LQT, QRS widening, Torsade de Pointes, cardiomyopathy, or ventricular arrhythmia. LQT is the most common cardiac adverse event of CQ treatment and this is the result of abnormal repolarization of the ventricular myocardium resulting<sup>16</sup>. The mechanism by which HCQ or CQ causes LQT is not well understood. A study of sinoatrial node myocyte in guinea pig demonstrated inhibitory effects of HCQ on the <sup>9</sup>hyperpolarization activated current ion channels along with delayed rectifier potassium currents, and L-type calcium ion currents<sup>20</sup>. This may associate with a proposed mechanism by which intractable action potentials in cardiac myocytes induced prolongation of QT interval due to inhibition of depolarization and repolarization from abnormal ion currents.

In our presented cases, QT prolongation was more than 500 ms, denoting the high-risk group for malignant arrhythmia. There were no risk factors likely to serve as a risk factor to have cardiotoxicity due to CQ use in both patients such as liver disease and renal impairment<sup>21</sup>. Discontinuation of CQ led to a dramatic delayed of LQT suggested the LQT due to CQ itself. With CQ/HCQ as one of the COVID-19 treatment candidates, the clinician needs to monitor the QT interval frequently<sup>22</sup>. Further investigation into the mechanism of action of HCQ, and possible risk



factors to have cardiac toxicities needs to be further elucidated.

### CONCLUSION

During awaiting adequate randomized controlled clinical trials, many national guidelines recommended CQ/HCQ use as a therapeutic option of COVID-19. Although CQ/HCQ exhibit antiviral against SARS-CoV-2 and anti-inflammation properties on COVID-19 patients, its potential side effects especially cardiotoxicity should be considered to monitor during the therapy.

### ACKNOWLEDGMENTS

<sup>15</sup> We would like to thank to the patients and HT Editorial Service for the assistance during manuscript preparation.

#### Funding source

This study received no external funding.

#### Ethical approval

All patients provided written consents prior to be included in this case series. They <sup>13</sup> proved that they cannot be recognized through the paper; and we have fully anonymized the case report.

#### Conflict of interest

Authors do not have any conflict of interests.

#### Author contribution

SM conceived and designed the study. PDW, DGWA, and PGP were responsible for data collection and acquisition of data. PDW, PGP, DGWA, EB, HH and SM analysed and/or interpreted the data. PDW, EB, HH and SM wrote the initial <sup>11</sup> manuscript. HH, and SM critically revised <sup>14</sup> manuscript. All authors have read the final manuscript.

### REFERENCES

- Rodriguez-Morales AJ, Cardona-Ospina JA, Gutierrez-Ocampo E, Villamizar-Pena R, Holguin-Rivera Y, Escalera-Antezana JP, *et al.* Clinical, laboratory and imaging features of COVID-19: A systematic review and meta-analysis. *Travel Med Infect Dis.*; **34**:101623 (2020).
- Harapan H, Itoh N, Yufika A, Winardi W, Keam S, Te H, *et al.* Coronavirus disease 2019 (COVID-19): A literature review. *J Infect Public Health.*; **13**: 667-73 (2020).
- Sharun K, Tiwari R, Iqbal Yattoo M, Patel SK, Natesan S, Dhama J, *et al.* Antibody-based immunotherapeutics and use of convalescent plasma to counter COVID-19: advances and prospects. *Expert Opin Biol Ther.* **20**:1033-46 (2020).
- Frediansyah A, Tiwari R, Sharun K, Dhama K, Harapan H. Antivirals for COVID-19: A critical review. *Clin Epidemiol and Global Health.* **9**:90-98 (2021).
- Rabaan AA, Al-Ahmed SH, Sah R, Al-Tawfiq JA, Al-Qaaneh AM, Al-Jamea LH, *et al.* Recent advances in vaccine and immunotherapy for COVID-19. *Hum Vaccin Immunother.* **16**(12):3011-3022 (2020).
- Frediansyah A, Nainu F, Dhama K, Mudatsir M, Harapan H. Remdesivir and its antiviral activity against COVID-19: A systematic review. *Clin Epidemiol Glob Health.* **9**:123-127 (2021).
- Keam S, Megawati D, Patel SK, Tiwari R, Dhama K, Harapan H. Immunopathology and immunotherapeutic strategies in severe acute respiratory syndrome coronavirus 2 infection. *Rev Med Virol.*; **30**: e2123 (2020).
- Devaux CA, Rolain JM, Colson P, Raoult D. New insights on the antiviral effects of chloroquine against coronavirus: what to expect for COVID-19? *Int J Antimicrob Agents.*; **55**:105938 (2020).
- Geleris J, Sun Y, Platt J, Zucker J, Baldwin M, Hripesak G, *et al.* Observational Study of Hydroxychloroquine in Hospitalized Patients with Covid-19. *N Engl J Med.*; **382**: 2411-8 (2020).
- Wilson KC, Chotirmall SH, Bai C, Rello J. COVID-19: interim guidance on management pending empirical evidence, **3** (2020).
- Hu TY, Frieman M, Wolfram J. Insights from nanomedicine into chloroquine efficacy against COVID-19. *Nature Nanotechnology.*; **15**:247-9 (2020).
- Tripathy S, Dassarma B, Roy S, Chabalala H, Matsabisa MG. A review on possible modes of actions of Chloroquine/Hydroxychloroquine: Repurposing against SAR-COV-2 (COVID 19) pandemic. *International Journal of Antimicrobial Agents.*; 106028 (2020).
- Borba M, de Almeida Val F, Sampaio VS, Alexandre MA, Melo GC, Brito M, *et al.* Chloroquine diphosphate in two different dosages as adjunctive therapy of hospitalized patients with severe respiratory syndrome in the context of coronavirus (SARS-CoV-2) infection: Preliminary safety results of a

- randomized, double-blinded, phase IIb clinical trial (CloroCovid-19 Study). MedRxiv. 2020.
14. Falcão MB, de Góes Cavalcanti LP, Filgueiras Filho NM, de Brito CAA. Case Report: Hepatotoxicity Associated with the Use of Hydroxychloroquine in a Patient with COVID-19. *Am J Trop Med Hyg.*; **102**: 1214-6 (2020).
  15. Maillart E, Leemans S, Van Noten H, Vandergraesens T, Mahadeb B, Salaouatchi MT, *et al.* A case report of serious haemolysis in a glucose-6-phosphate dehydrogenase-deficient COVID-19 patient receiving hydroxychloroquine. *Infectious Diseases*: 1-3 (2020).
  16. European Society of C. ESC guidance for the diagnosis and management of CV disease during the COVID-19 pandemic. *ESC* (2020).
  17. Yang D-H, Leong P-Y, Sia S-K, Wang Y-H, Wei JC-C. Long-term hydroxychloroquine therapy and risk of coronary artery disease in patients with systemic lupus erythematosus. *J Clin Med*; **8**: 796 (2019).
  18. Cusnir I, Dobing S, Jones N, Russell A. Antimalarial Drugs Alone May Still Have a Role in Rheumatoid Arthritis. *JCR: J Clin Rheumatol*; **21**: 193-5 (2015).
  19. Lee YH. Chronic hydroxychloroquine/chloroquine exposure for connective tissue diseases and risk of Alzheimer's disease. *Ann Rheum Dis*; **78**: e137 (2019).
  20. Capel RA, Herring N, Kalla M, Yavari A, Mirams GR, Douglas G, *et al.* Hydroxychloroquine reduces heart rate by modulating the hyperpolarization-activated current If: Novel electrophysiological insights and therapeutic potential. *Heart rhythm.*; **12**: 2186-94 (2015).
  21. Chorin E, Dai M, Shulman E, Wadhwani L, Cohen RB, Barbhuiya C, *et al.* The QT interval in patients with SARS-CoV-2 infection treated with hydroxychloroquine/azithromycin. *Nat Med.*; **26**: 808-809 (2020).
  22. Monzani A, Genoni G, Scopinaro A, Pistis G, Kozel D, Secco GG. QTc evaluation in COVID-19 patients treated with chloroquine/hydroxychloroquine. *Eur J Clin Invest.*; **50**: e13258 (2020).

# Chloroquine-induced Prolonged QT Interval in COVID-19 Patients in Indonesia: Case Series

## ORIGINALITY REPORT

15%

SIMILARITY INDEX

9%

INTERNET SOURCES

11%

PUBLICATIONS

3%

STUDENT PAPERS

## PRIMARY SOURCES

1

Submitted to Udayana University

Student Paper

1%

2

[ir.ymlib.yonsei.ac.kr](http://ir.ymlib.yonsei.ac.kr)

Internet Source

1%

3

Shaoke Lou, Tianxiao Li, Mark Gerstein.  
"Constructing a multiple-layer interactome for SARS-CoV-2 in the context of lung disease: Linking the virus with human genes and co-infecting microbes", Cold Spring Harbor Laboratory, 2021

Publication

1%

4

Fatah Chérifi, Fatima Laraba-Djebari.  
"Bioactive Molecules Derived from Snake Venoms with Therapeutic Potential for the Treatment of Thrombo-Cardiovascular Disorders Associated with COVID-19", The Protein Journal, 2021

Publication

1%

5

Micheli Mainardi Pillat, Arne Krüger, Lara Mendes Ferreira Guimarães, Claudiana

1%



Lameu et al. " Insights in Chloroquine Action: Perspectives and Implications in Malaria and - 19 ", Cytometry Part A, 2020

Publication

6

Nicolás Padilla-Raygoza, Oscar Ulises Vega-Jimenez, Andrea García Juárez, María de Jesús Gallardo-Luna et al. "Effect of Co-Morbidities on Mortality from COVID-19 in Mexico: an Ecological Study", Biomedical and Pharmacology Journal, 2021

Publication

1 %

7

[www.balimedicaljournal.org](http://www.balimedicaljournal.org)

Internet Source

1 %

8

[thewest.com.au](http://thewest.com.au)

Internet Source

1 %

9

Alexander Edo Tondas, Rolando Agustian Halim, Moza Guyanto. "Minimal or No Touch Electrocardiography Recording and Remote Heart Rhythm Monitoring during COVID-19 Pandemic Era", Indonesian Journal of Cardiology, 2020

Publication

1 %

10

[www.cureus.com](http://www.cureus.com)

Internet Source

1 %

11

[www.medscape.com](http://www.medscape.com)

Internet Source

1 %

[www.vrp.com](http://www.vrp.com)

12

Internet Source

1 %

13

E. Maillart, S. Leemans, H. Van Noten, T. Vandergraesen, B. Mahadeb, M. T. Salaouatchi, D. De Bels, P. Clevenbergh. "A case report of serious haemolysis in a glucose-6-phosphate dehydrogenase-deficient COVID-19 patient receiving hydroxychloroquine", Infectious Diseases, 2020

Publication

1 %

14

[www.scielo.br](http://www.scielo.br)

Internet Source

1 %

15

Irfan Ullah, Kiran Shafiq Khan, Muhammad Junaid Tahir, Ali Ahmed, Harapan Harapan. "Myths and conspiracy theories on vaccines and COVID-19: Potential effect on global vaccine refusals", Vacunas, 2021

Publication

1 %

16

[www.jmir.org](http://www.jmir.org)

Internet Source

1 %

17

J Stone. "A case of reversible amnesia", Postgraduate Medical Journal, 1/1/2001

Publication

&lt;1 %

18

Jonas L Isaksen, Anders Gaarsdal Holst, Adrian Pietersen, Jonas Bille Nielsen, Claus Graff, Jorgen K Kanter. "Chloroquine, but not

&lt;1 %

# hydroxychlorquine, prolongs the QT interval in a primary care population", Cold Spring Harbor Laboratory, 2020

Publication

---

19	biotechnologyforbiofuels.biomedcentral.com	<1 %
Internet Source		

---

20	eurjrheumatol.org	<1 %
Internet Source		

---

21	publichealth.jmir.org	<1 %
Internet Source		

---

---

Exclude quotes      On

Exclude matches      Off

Exclude bibliography      On